# Clinical signs of Leishmaniosis



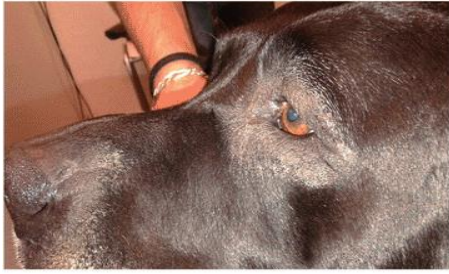

**Blepharitis**



**Nodular dermatitis**



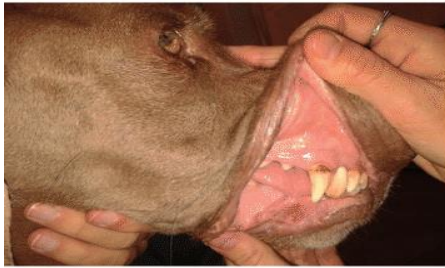

**Anemia**



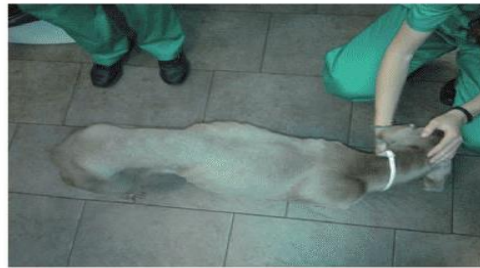

**cachexia**



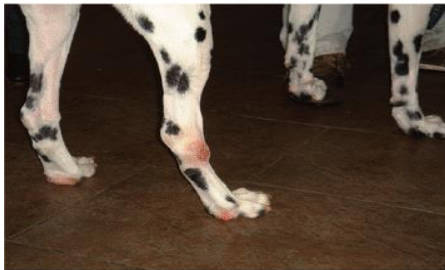

**Skin granuloma**



**Blepharitis and ulcerative nasal dermatitis**



**Onychogryphosis**



**Apathy and muscular atrophy**